University of Mosul Lecture No: 12

College of Veterinary Medicine

Date:2024-2025

Unit of Scientific Affair https://uomosul.edu.iq/veterinarymedicine/

Website: https://www.researchgate.net/profile/Thekra-Saleh?ev=hdr\_xprf

Lecture title: Muscles of fore limbs extensor and flexor muscles

Lecturer Affiliation: Thekra Fadel Saleh, BVMS, MSc.

Scientific degree ( Lecturer Assistant.), Department of Anatomy, College of

Veterinary Medicine, University of Mosul, Mosul, Iraq

**Summary:** extensor and flexor muscles of fore limbs

- 1-Common digital extensor m.
- 2- lateral digital extensor m.
- 3-Lateral ulnar m.
- 4- Oblique carpal extensor m.

Caudal digital flexor muscles:

1-Superficial digital flexor m.

2-Deep digital flexor m.



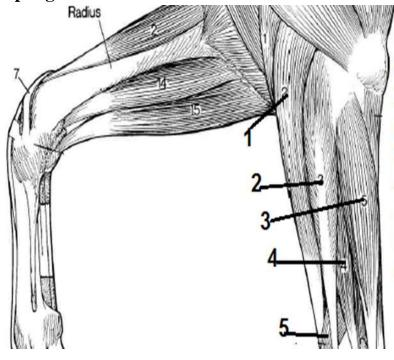

1-Extensor carpi radialis.
2-common digital extensor m.
3-lateral ulnar m.
4-lateral dgital extensor m.
5-Obliquecarpal extensor m.

University of Mosul Lecture No: 12

**College of Veterinary Medicine** 

Date:2024-2025

Unit of Scientific Affair https://uomosul.edu.iq/veterinarymedicine/

Website: https://www.researchgate.net/profile/Thekra-Saleh?ev=hdr\_xprf

